

### Diabetic eye disease: A treatable complication of diabetes

Mr. Ian Pearce

Royal Liverpool University Hospital, UK

Date of preparation: September 2017 | G.MKT.SM.STH.09.2017.1464 | UKMED08170246a | L.PT.MKT.09.2017.1622 The Vision Academy is an educational initiative that is fully funded by Bayer.



#### **Financial disclosures**

- Honoraria / advisory boards / consultant for:
  - Alcon
  - Bayer
  - Novartis
  - Roche



## What do diabetologists need to know about diabetic eye disease?

- The terminology and methods used by ophthalmologists when assessing patients with diabetic eye disease
- The key stages in the progression of diabetic eye disease
- The patients most at risk of significant disease worsening and visual impairment
- The importance of gains in vision on the quality of life of patients with diabetic eye disease
- The factors for determining treatment choice in patients with diabetic eye disease
- That intravitreal anti-VEGF therapy facilitates visual improvement and regression of retinopathy<sup>1</sup>



#### **Diabetes can result in a range of serious health consequences**

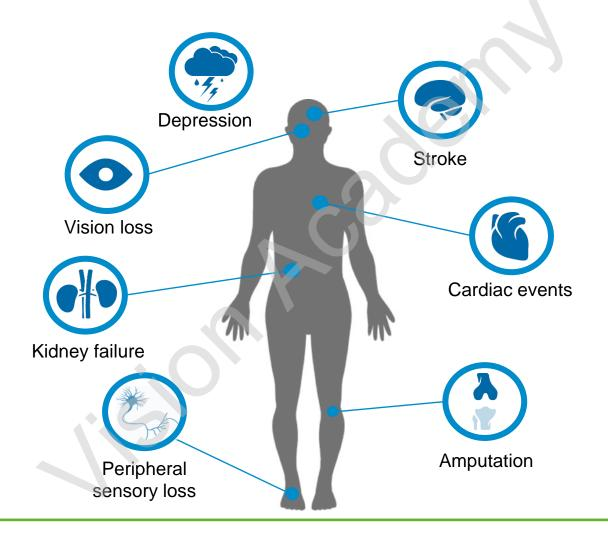

Facts and stats (Oct 2016). Available at: www.diabetes.org.uk/Professionals/Position-statements-reports/Statistics/. Accessed September 2017. Stino A *et al. J Diabetes Investig* 2017; 8 (5): 646–655. Diabetes. Available at: www.who.int/mediacentre/infographic/diabetes/en. Accessed September 2017.



# Vision loss is the most-feared complication of diabetes among patients

Complications that patients (n=206) were most concerned with at the time of diabetes diagnosis:<sup>1</sup>

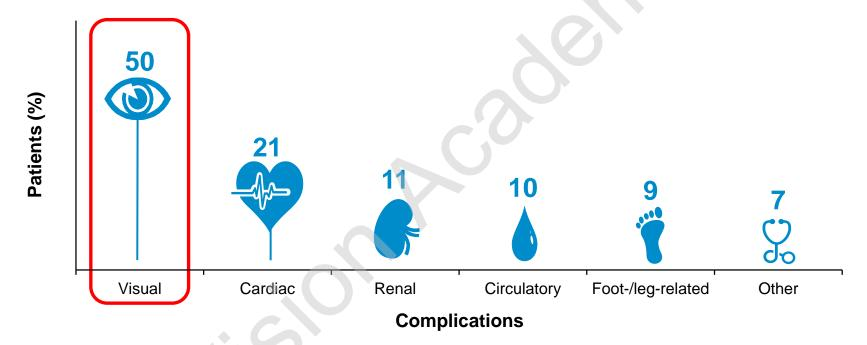

 Diabetic retinopathy is the most common cause of vision loss in patients with diabetes, and is a leading cause of blindness among working-age adults<sup>2–4</sup>

1. Strain WD *et al. Diabetes Res Clin Pract* 2014; 105 (3): 302–312. 2. The Silver Book: Diabetic Retinopathy; 2016. Available at: http://www.silverbook.org/publication/diabetic-retinopathy. Accessed September 2017. 3. Facts about diabetic eye disease. Available at: https://nei.nih.gov/health/diabetic/retinopathy. Accessed September 2017. 4. Zheng Y *et al. Indian J Ophthalmol* 2012; 60 (5): 428–431.



- Visual acuity is measured according to the size of letters that can be viewed on a standardized chart at various distances<sup>1</sup>
- A range of **imaging techniques** are routinely employed by ophthalmologists when screening for diabetic eye disease, including:

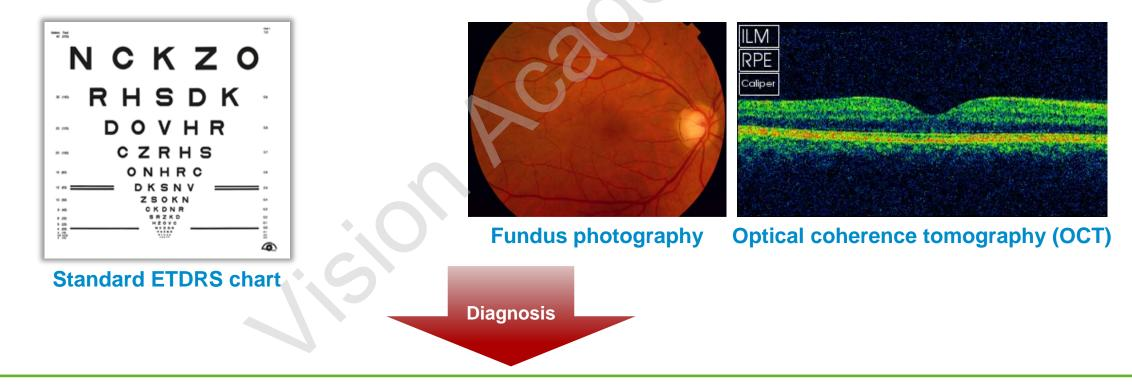



ETDRS, Early Treatment Diabetic Retinopathy Study; OCT, optical coherence tomography.

1. Facts about diabetic eye disease. Available at: https://nei.nih.gov/health/diabetic/retinopathy. Accessed September 2017.



- Diabetic retinopathy (DR) is a term describing microvascular abnormalities in the retina of patients with diabetes<sup>1</sup>
- Diabetic macular edema (DME) is a manifestation of DR, characterized by accumulation of fluid from leaking blood vessels in the central portion of the retina<sup>1,2</sup>

Stages of DR (Increasing level of severity)

#### Background

DME, diabetic macular edema; DR, diabetic retinopathy.

1. Schmidt-Erfurth U et al. Ophthalmologica 2017; 237 (4): 185–222.

2. Facts about diabetic eye disease. Available at: https://nei.nih.gov/health/diabetic/retinopathy. Accessed September 2017





- Diabetic retinopathy (DR) is a term describing microvascular abnormalities in the retina of patients with diabetes<sup>1</sup>
- Diabetic macular edema (DME) is a manifestation of DR, characterized by accumulation of fluid from leaking blood vessels in the central portion of the retina<sup>1,2</sup>

Stages of DR (Increasing level of severity)

Background Pre-proliferative



DME, diabetic macular edema; DR, diabetic retinopathy.

1. Schmidt-Erfurth U et al. Ophthalmologica 2017; 237 (4): 185–222.

2. Facts about diabetic eye disease. Available at: https://nei.nih.gov/health/diabetic/retinopathy. Accessed September 2017



- Diabetic retinopathy (DR) is a term describing microvascular abnormalities in the retina of patients with diabetes<sup>1</sup>
- Diabetic macular edema (DME) is a manifestation of DR, characterized by accumulation of fluid from leaking blood vessels in the central portion of the retina<sup>1,2</sup>

Stages of DR (Increasing level of severity)

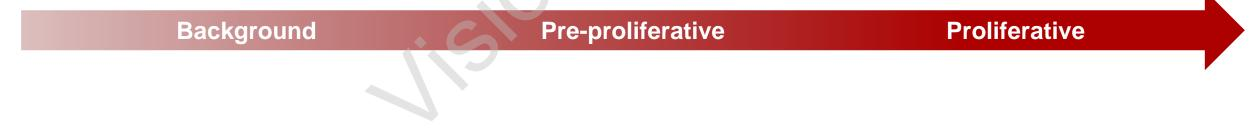



DME, diabetic macular edema; DR, diabetic retinopathy.

1. Schmidt-Erfurth U et al. Ophthalmologica 2017; 237 (4): 185–222.

2. Facts about diabetic eye disease. Available at: https://nei.nih.gov/health/diabetic/retinopathy. Accessed September 2017

# Loss of vision can greatly affect the ability of patients to perform everyday activities

- The DR Barometer Study was conducted across 41 countries worldwide
  - 4,340 adults with diabetes and 2,329 healthcare professionals provided information about experiences of living with, managing and treating diabetes, DR and DME
  - Of respondents with vision loss due to DR or DME:

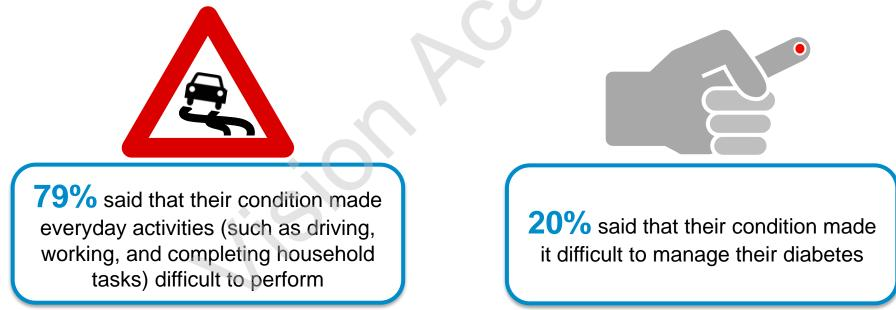



# 5-letter gains in vision provide clinically meaningful results for the patient

- It is important to determine when an improvement in vision becomes clinically meaningful
- 5-letter gains in vision have been shown to significantly increase the ability of patients to:<sup>1</sup>

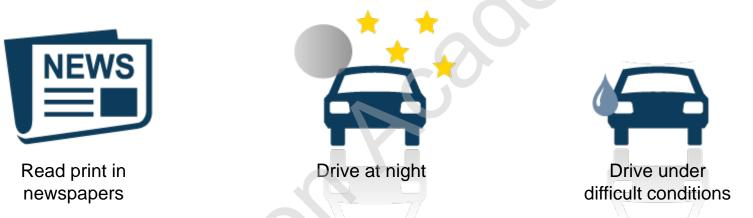

- Visual acuity in the better-seeing eye is a major contributor to health-related quality of life<sup>2</sup>
  - Visual acuity in the worse-seeing eye is also important, though to a lesser extent



# 5-letter gains in vision provide clinically meaningful results for the patient

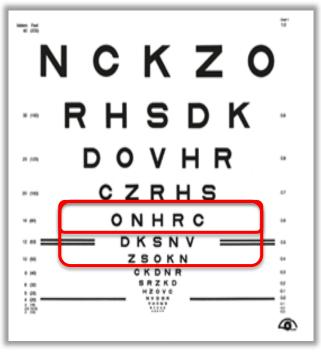

**Standard ETDRS chart** 

- 5 letters = one line of vision
- 5 letters could be the difference between a patient being able to drive or not
- **Gaining 3 lines of vision** = doubling your visual angle



ETDRS, Early Treatment Diabetic Retinopathy Study; OCT, optical coherence tomography. 1. Facts about diabetic eve disease. Available at: https://nei.nih.gov/health/diabetic/retinopathy. Accessed September 2017.



### **Evolution of treatment options for DME**



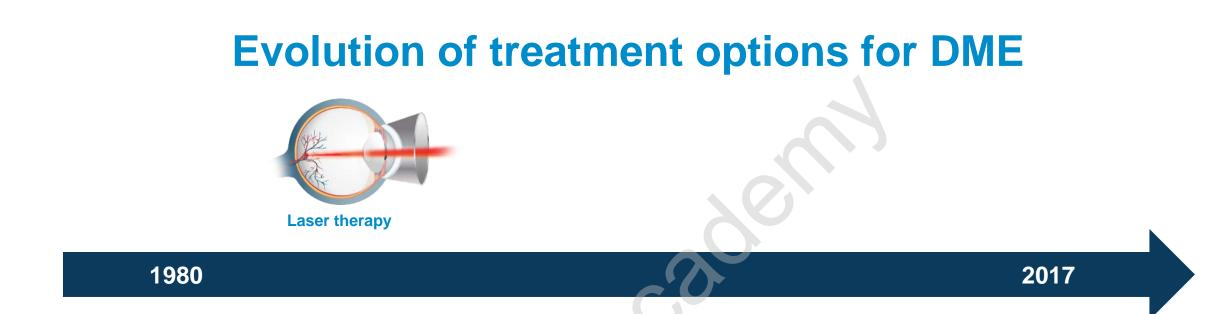

• Laser therapy achieves vision stability compared with the natural disease progression<sup>1,2</sup>

DME, diabetic macular edema; ETDRS, Early Treatment Diabetic Retinopathy Study.

1. ETDRS Research Group. Arch Ophthalmol 1985; 103 (12): 1796–1806.

2. Deschler EK et al. Semin Ophthalmol 2014; 29 (5-6): 290-300.



#### **Evolution of treatment options for DME**

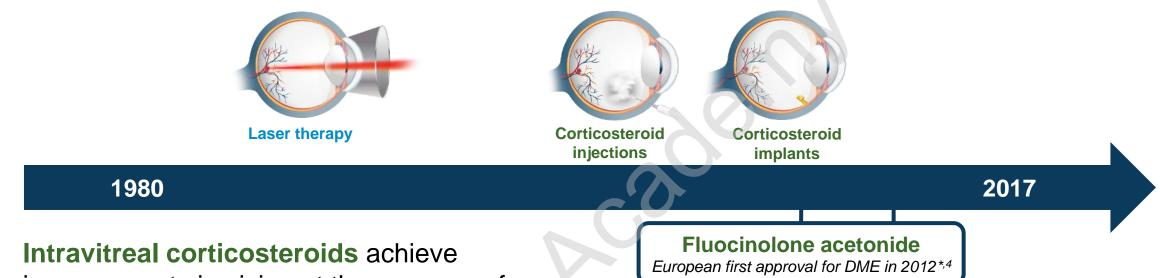

improvements in vision at the expense of an increased risk of cataract, elevated intraocular pressure and steroid-induced glaucoma<sup>1–3</sup>

Dexamethasone

*European approval for DME in 2014<sup>5</sup>* 

\*Approval for the treatment of vision impairment due to DME granted in 17 European countries between 2012 and 2015. DME, diabetic macular edema.

1. Steroid induced glaucoma. Available at: http://eyewiki.aao.org/Steroid\_induced\_Glaucoma. 2. Goñi FJ et al. Ophthalmol Ther 2016; 5 (1): 47–61.

3. Boyer DS et al. Ophthalmology 2014; 121: 1904–1914. 4. Alimera's Iluvien gets its first EU green light in Austria. Available at:

http://www.pharmatimes.com/news/alimeras\_iluvien\_gets\_its\_first\_eu\_green\_light\_in\_austria\_977432. 5. Allergan's Ozurdex approved for DME in Europe. Available at:

https://www.thepharmaletter.com/article/allergan-s-ozurdex-approved-for-dme-in-europe. All websites accessed September 2017.



#### **Evolution of treatment options for DME**

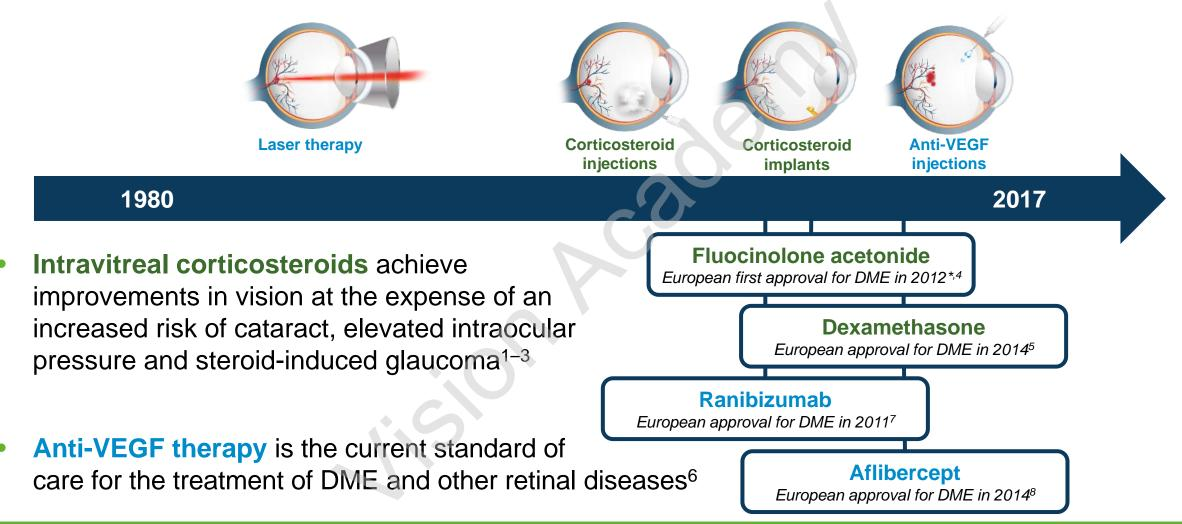

\*Approval for the treatment of vision impairment due to DME granted in 17 European countries between 2012 and 2015. DME, diabetic macular edema; VEGF, vascular endothelial growth factor. 1. Steroid induced glaucoma. Available at: http://eyewiki.aao.org/Steroid\_induced\_Glaucoma. 2. Goñi FJ *et al. Ophthalmol Ther* 2016; 5 (1): 47–61. 3. Boyer DS *et al. Ophthalmology* 2014; 121 (10): 1904–1914. 4. Alimera's Iluvien gets its first EU green light in Austria. Available at: http://www.pharmatimes.com/news/alimeras\_iluvien\_gets\_its\_first\_eu\_green\_light\_in\_austria\_977432. 5. Allergan's Ozurdex approved for DME in Europe. Available at: https://www.thepharmaletter.com/article/allergan-s-ozurdex-approved-for-dme-in-europe. 6. Lanzetta P *et al. Graefes Arch Clin Exp Ophthalmol* 2017; 255 (7): 1259–1273. 7. Novartis' Lucentis wins new approval in Europe. Available at: http://www.pharmatimes.com/news/novartis\_lucentis\_wins\_new\_approval\_in\_europe\_979809. 8. EYLEA® (aflibercept) injection receives EU approval for the treatment of diabetic macular edema (DME). Available at: http://investor.regeneron.com/releasedetail.cfm?releaseid=865393. All websites accessed September 2017.





### **Role of anti-VEGF agents in DME**

DME, diabetic macular edema; VEGF, vascular endothelial growth factor.



# 2011: The RESTORE study demonstrated superior visual outcomes with ranibizumab monotherapy than with laser

- Phase III, multicenter, laser-controlled trial in patients treated with ranibizumab for visual impairment due to DME
  - Visual gains were highest in the ranibizumab monotherapy arm at the primary endpoint of 12 months

The RESTORE study was the first study to demonstrate that anti-VEGF monotherapy provides significantly superior benefit over laser in patients with vision loss due to DME

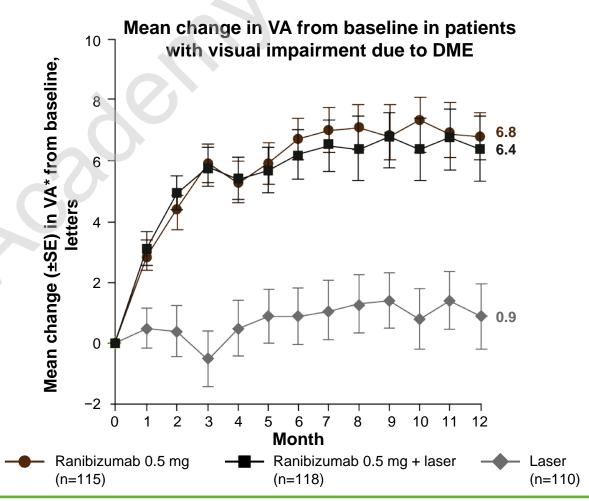



\*VA measured as BCVA. BCVA, best corrected visual acuity; DME, diabetic macular edema; SE, standard error; VA, visual acuity; VEGF, vascular endothelial growth factor. Mitchell P *et al. Ophthalmology* 2011; 118 (4): 615–625.

#### 2015: In Protocol I, visual gains with ranibizumab were maintained for 5 years with the need for progressively fewer injections

 Phase III, multicenter trial in patients with DME treated with intravitreal ranibizumab and either prompt or deferred laser therapy<sup>1</sup>

> Disease activity appears to plateau in DME despite decreasing dosing over time; this may be explained by the **disease-modifying mechanism of** VEGF inhibition<sup>3</sup>

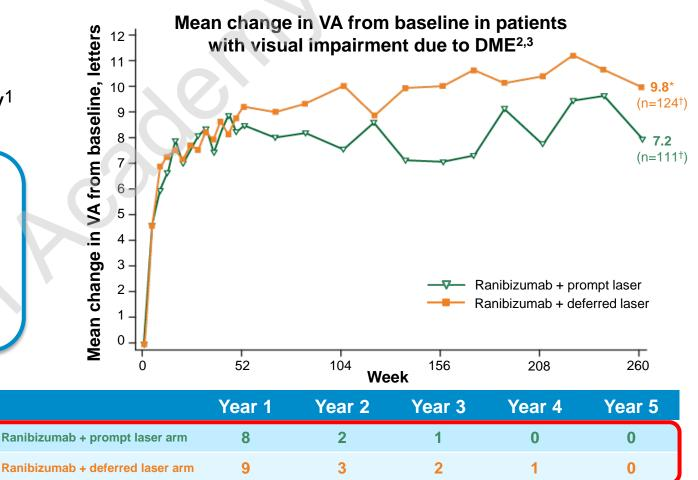

\*Ranibizumab + prompt laser vs. ranibizumab + deferred laser: *P*=0.09 (adjusted for baseline VA). <sup>†</sup>Study participants completing the 5-year follow-up. DME, diabetic macular edema; SE, standard error; VA, visual acuity; VEGF, vascular endothelial growth factor.

1. Diabetic Retinopathy Clinical Research Network et al. Ophthalmology 2010; 117 (6): 1064–1077. 2. Elman MJ et al. Ophthalmology 2015; 122 (2): 375–381.

Injections

3. Schmidt-Erfurth U et al. Ophthalmologica 2017; 237 (4): 185-222.



## 2015: In Protocol T, superior visual outcomes were achieved with aflibercept than with either comparator at the primary endpoint\*,<sup>†</sup>

 Phase III, NIH-funded trial comparing the efficacy of aflibercept, bevacizumab<sup>‡</sup>, and ranibizumab<sup>§</sup> for the treatment of visual impairment due to DME<sup>1</sup>

Rapid and robust gains in vision were achieved across all anti-VEGF study arms with intensive treatment in Year 1, but they were highest with aflibercept<sup>1</sup> Changes in VA in patients with DME treated with aflibercept, bevacizumab, or ranibizumab<sup>1</sup>

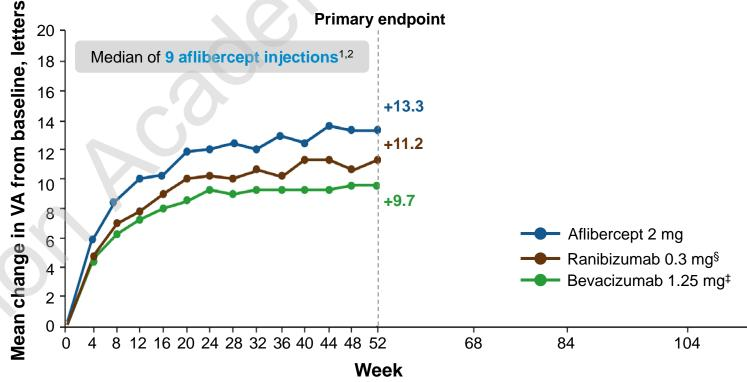

Patient numbers at Year 1: aflibercept, n=208; bevacizumab, n=206; ranibizumab, n=206.

\*Anti-VEGF treatment posology not in accordance with EMA labeling. †Aflibercept vs. bevacizumab, *P*<0.001; aflibercept vs. ranibizumab, *P*=0.034; ranibizumab vs. bevacizumab, *P*=0.12 (all *P*-values adjusted for baseline VA and multiple comparisons). <sup>‡</sup>Bevacizumab is not licensed for the treatment of visual impairment due to DME. <sup>§</sup>The licensed dose for ranibizumab outside the USA is 0.5 mg; please consult your local prescribing information. DME, diabetic macular edema; EMA, European Medicines Agency; NIH, National Institutes of Health; VA, visual acuity; VEGF, vascular endothelial growth factor.



1. Diabetic Retinopathy Clinical Research Network. N Engl J Med 2015; 372 (13): 1193–1203. 2. Diabetic Retinopathy Clinical Research Network. N Engl J Med 2015; 372 (13): 1193–1203 – Supplementary appendix. 3. Wells JA et al. Ophthalmology 2016; 123 (6): 1351–1359.

#### **2016: In Protocol T, visual outcomes were maintained in Year 2, with fewer injections required compared with Year 1**\*,<sup>†</sup>

 Phase III, NIH-funded trial comparing the efficacy of aflibercept, bevacizumab<sup>‡</sup>, and ranibizumab<sup>§</sup> for the treatment of visual impairment due to DME<sup>1</sup>

Rapid and robust gains in vision were achieved across all anti-VEGF study arms with intensive treatment in Year 1, but they were highest with aflibercept<sup>1</sup>

Visual gains were maintained in Year 2, with the need for **fewer injections** than in Year 1<sup>1–3</sup> Changes in VA in patients with DME treated with aflibercept, bevacizumab, or ranibizumab<sup>1,3</sup>

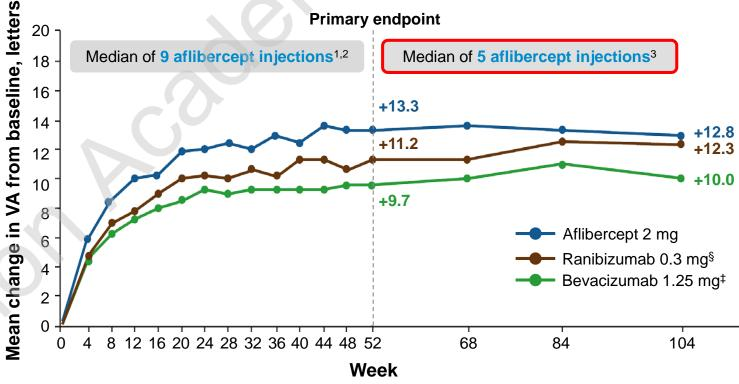

Patient numbers at Year 2: aflibercept, n=201; bevacizumab, n=185; ranibizumab, n=191.

\*Anti-VEGF treatment posology not in accordance with EMA labeling. †Aflibercept vs. bevacizumab, *P*=0.02; aflibercept vs. ranibizumab, *P*=0.47; ranibizumab vs. bevacizumab, *P*=0.11 (all *P*-values adjusted for baseline VA and multiple comparisons). <sup>‡</sup>Bevacizumab is not licensed for the treatment of visual impairment due to DME. <sup>§</sup>The licensed dose for ranibizumab outside the USA is 0.5 mg; please consult your local prescribing information. DME, diabetic macular edema; EMA, European Medicines Agency; NIH, National Institutes of Health; VA, visual acuity; VEGF, vascular endothelial growth factor.



1. Diabetic Retinopathy Clinical Research Network. N Engl J Med 2015; 372 (13): 1193–1203. 2. Diabetic Retinopathy Clinical Research Network. N Engl J Med 2015; 372 (13): 1193–1203 – Supplementary appendix. 3. Wells JA et al. Ophthalmology 2016; 123 (6): 1351–1359.

### 2016: In Protocol T, the average change in VA over 2 years was superior with aflibercept than with either comparator in patients with worse baseline vision\*,<sup>†</sup>

The average change in visual acuity over time with each anti-VEGF agent is represented by the corresponding area under the curve

The AUC was greater with aflibercept than with either comparator, demonstrating the superiority of aflibercept in patients with baseline vision worse than 69 letters<sup>1</sup> Mean change in VA from baseline over 2 years in patients with DME and baseline vision worse than 69 letters<sup>1,2</sup>

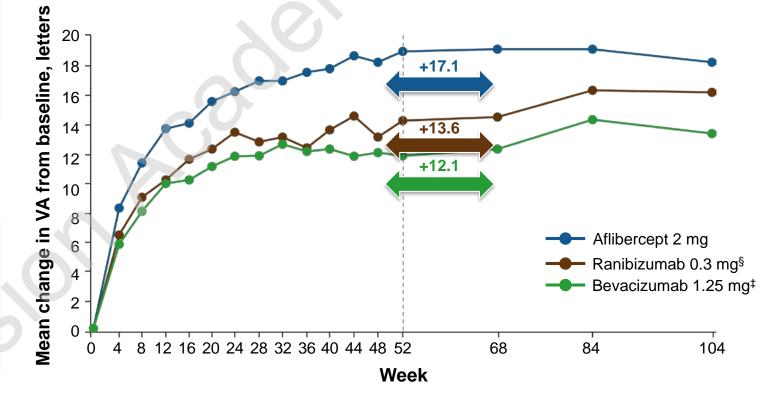

Patient numbers at Year 2: aflibercept, n=98; bevacizumab, n=92; ranibizumab, n=94.

\*Anti-VEGF treatment posology not in accordance with EMA labeling. <sup>†</sup>Aflibercept vs. bevacizumab, *P*<0.001; aflibercept vs. ranibizumab, *P*=0.009; ranibizumab vs. bevacizumab, *P*=0.35 (all *P*-values adjusted for baseline VA and multiple comparisons). <sup>‡</sup>Bevacizumab is not licensed for the treatment of visual impairment due to DME. <sup>§</sup>The licensed dose for ranibizumab outside the USA is 0.5 mg; please consult your local prescribing information. AUC, area under the curve; DME, diabetic macular edema; VA, visual acuity; VEGF, vascular endothelial growth factor.

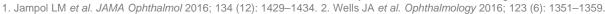





### Disease modifying effects of anti-VEGF therapy



#### **Disease modifying effects of anti-VEGF therapy**

Level	Severity
10	No retinopathy
20	Very mild non-proliferative DR
35	Mild non-proliferative DR
43	Moderate non-proliferative DR
47	Moderately severe non-proliferative DR
53A–D	Severe non-proliferative DR
53E	Very severe non-proliferative DR
61	Mild proliferative DR
65	Moderate proliferative DR
71, 75	High-risk proliferative DR
81, 85	Advanced proliferative DR

#### Abbreviated summary of the DRSS<sup>1</sup>

 The Diabetic Retinopathy Severity Scale (DRSS) is a staging system for grading the severity of DR<sup>1</sup>

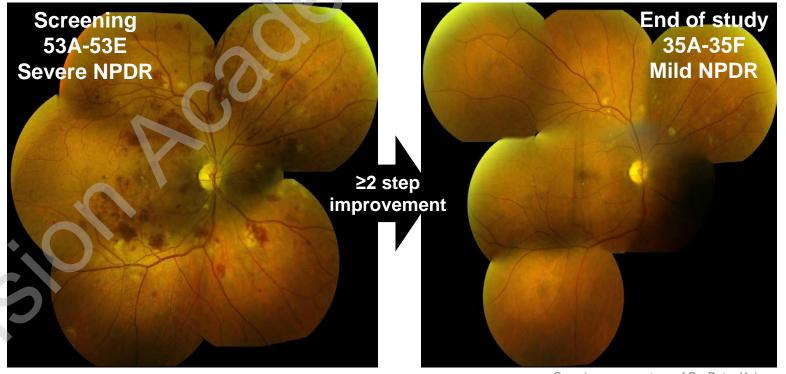

Case images courtesy of Dr. Peter Kaiser.



DR, diabetic retinopathy; DRSS, Diabetic Retinopathy Severity Scale; NPDR, non-proliferative diabetic retinopathy; VEGF, vascular endothelial growth factor. 1. Davis MD *et al. Invest Ophthalmol Vis Sci* 1998; 39 (2): 233–252.

### 2016: In VIVID and VISTA, aflibercept demonstrated superior visual outcomes to laser for the treatment of DME

- In the Phase III VIVID and VISTA trials, aflibercept demonstrated significant superiority over laser in the mean change in BCVA from baseline to Week 52<sup>1</sup>
- In VIVID, nearly half of the patients treated with intravitreal aflibercept had a ≥2-step improvement in DRSS at Week 148<sup>2</sup>

These data support previous observations that anti-VEGF agents may alter the underlying pathogenesis of DR beyond just the macula, which is the likely reason that anti-VEGF dosing needs decrease over time in diabetic eye disease<sup>2</sup>

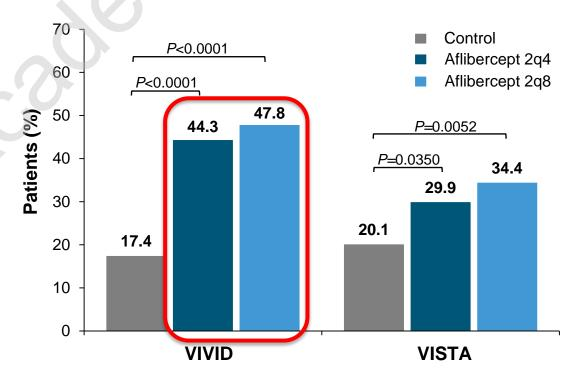

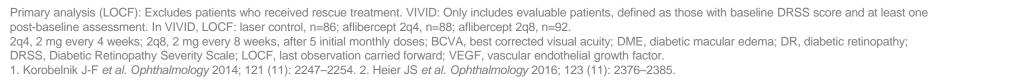

#### Percentage of patients with a ≥2-step improvement in DRSS from baseline to Week 148<sup>2</sup>



#### **Session summary**

 Small gains in vision can have a significant impact on the ability of patients to perform everyday activities<sup>1</sup>

 Anti-VEGF agents are the current standard of care in DME therapy and facilitate improvement of vision and disease regression in DME<sup>2–5</sup>

 Plateauing of DME disease activity over time, despite decreasing anti-VEGF dosing, may be explained by the disease-modifying mechanism of VEGF inhibition<sup>3</sup>

- DME, diabetic macular edema; VEGF, vascular endothelial growth factor.
- 1. Barzey V et al. Abstract and poster presented at the 15th European School for Advanced Studies in Ophthalmology (ESASO) Retina Academy 2015; Barcelona, Spain, October 22–24, 2015.
- 2. Elman MJ et al. Ophthalmology 2015; 122 (2): 375–381. 3. Heier JS et al. Ophthalmology 2016; 123 (11): 2376–2385.
- 4. Diabetic Retinopathy Clinical Research Network. N Engl J Med 2015; 372 (13): 1193–1203. 5. Wells JA et al. Ophthalmology 2016; 123 (6): 1351–1359.

